

# National Board of Examination - Journal of Medical Sciences

Volume 1, Issue 7, Pages 472-477, July 2023

DOI 10.61770/NBEJMS.2023.v01.i07.009

#### **CASE REPORT**

# A rare case of Prostatic abscess in an adolescent managed effectively by conservative medical management with antibiotics

Ojas Vijayanand Potdar<sup>1,\*</sup>, Akash Shah<sup>2</sup>, Mohammed Ayub Karamnabi Siddiqui,<sup>3</sup> Kaustubh Vaidya,<sup>4</sup> Prashant Sarawade<sup>1</sup> and Amrita Vikram Patkar<sup>2</sup>

<sup>1</sup>Senior Registrar in Urology, Grant Government Medical College and J.J. Group of Hospitals, Mumbai Central, Mumbai, Maharashtra-400008

<sup>2</sup>Clinical Associate, Urology Department Kokilaben Dhirubhai Ambani Hospital and Medical Research Institute, Mumbai.

<sup>3</sup>Head of Department of Urology, Grant Government Medical College and J.J. Group of Hospitals, Mumbai Central, Mumbai, Maharashtra-400008

<sup>4</sup>Assistant Professor in Urology, Grant Government Medical College and J.J. Group of Hospitals, Mumbai Central, Mumbai, Maharashtra-400008

<sup>5</sup>Senior registrar in General Surgery, Bharatratna Dr. Babasaheb Ambedkar Municipal General Hospital, Kandivali (W.), Mumbai, Maharashtra, India

Accepted: 12-June-2023 / Published Online: 18-July-2023

## Abstract

**Background:** Prostatic abscess is uncommon in adults and is infrequently noted in the paediatric population. Surgical drainage with adequate antibiotics is the current recommended management for prostatic abscess larger than 1 cm. However, it is still a topic debate that what should be the appropriate management of a prostatic abscess.

Case presentation: Herein, we present the case of a 16-year-old young adolescent patient with a large prostate abscess without any systemic disease who was successfully managed with antibiotics only and surgical drainage was not required for this patient.

**Conclusion:** Thus, we conclude that in a young adolescent patient with acute prostatic abscess, medical management with intravenous antibiotics deferring surgical drainage can be used an effective treatment option for management of this condition.

Keywords: prostatic abscess, antibiotics, MRI

\*Corresponding author: Ojas Vijayanand Potdar

Email: ojaspotdar@yahoo.com

## Background

The incidence of prostatic abscess is infrequent in the paediatric population. Surgical drainage with adequate antibiotics is the current recommended guideline for management of prostatic abscess larger than 1 cm [1]. However, it is still a gray area whether that is the only treatment. We present the case of a 16-year-old young adolescent patient with a large prostate abscess without any systemic disease who was successfully managed with antibiotics only and surgical drainage was not required for this patient.

## Case presentation

A 16-year-old adolescent boy came with complaints of fever and dysuria and difficulty in passing urine over a period of 5 days to the urology outpatient department. On examination, patient was febrile and was having tachycardia. Past history did not reveal any significant medical illness or past surgery. On Local examination, the penile shaft was normal the preputial skin was retractable. There was evidence of right sided scrotal swelling suggestive of right sided epididymo-orchitis (Figure 1).

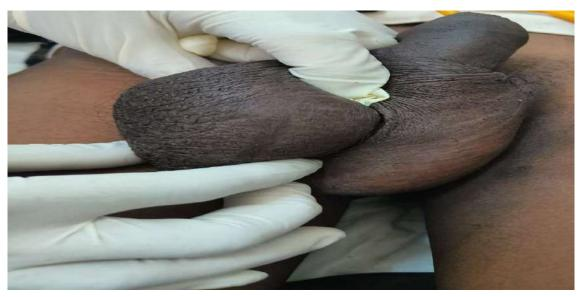

Figure 1. Clinical picture of the patient showing swelling over the right side of scrotum suggestive of right sided epididymo-orchitis.

Per rectal examination was painful and revealed boggy tender prostate. Patient was admitted and started on intravenous antibiotics in the form of piperacillin and tazobactam and was catheterised using a 14 F Foley catheter. Laboratory investigations revealed increased leucocyte count of

21000/mm³ with increased neutrophil count of 91% and a normal serum creatinine. Viral markers of Human Immunodeficiency Virus also came out negative Ultrasound revealed enlarged prostate with size 38 cc with multiple hypoechoic solid cystic areas within the prostate (Figure 2).

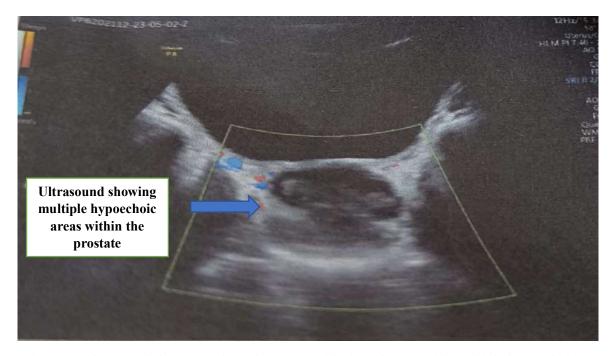

Figure 2. Ultrasound showing enlarged prostate with size of 38 cc with multiple hypoechoic areas within the prostate.

Patient further underwent Magnetic resonance imaging of the pelvis which showed a bulky prostate with a volume of 56 cc with associated significant periprostatic fat inflammation. Suggestive of prostatitis. Multiple pockets of collection

which appear T1W1 hypointense and T2W1 /STIR hyperintense with postcontrast peripheral enhancement suggestive of prostatic abscess with largest pocket of 21 cc (Figures 3 and 4).

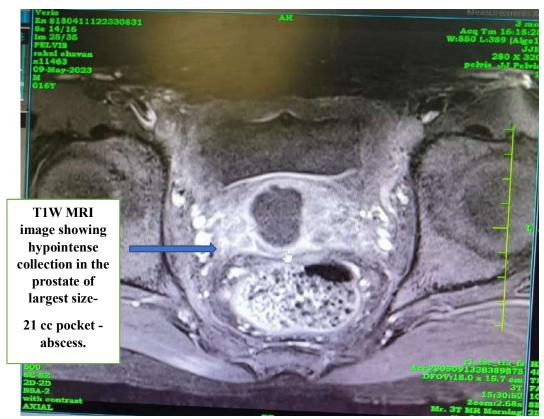

Figure 3. T1W MRI image showing hypointense collection in the prostate with largest pocket size-21 cc prostatic abscess.

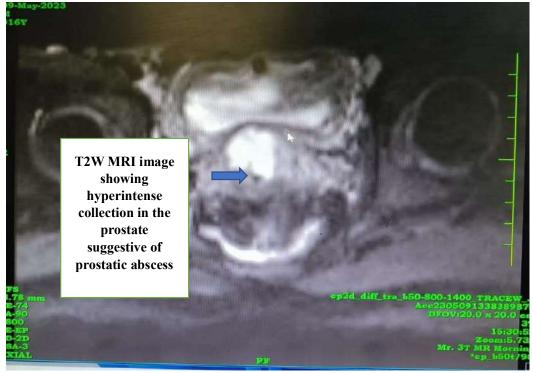

Figure 4. T2W MRI image showing hyperintense collection in the prostate suggestive of prostatic abscess.

Patient gradually improved over a period of 7 days of intravenous antibiotics and did not require surgical intervention. Thus, this case demonstrates successful management of rare prostatic abscess in an adolescent male with intravenous antibiotics without the need of surgical intervention.

#### Discussion

our review of According to literature, it is very rare for an adolescent to develop prostatic abscess and most of them will end up requiring surgical intervention to treat them. The incidence rate of Prostatic abscess in middle aged men is 0.2–0.5% [2]; however, it can occur at any age [3]. Escherichia coli and Klebsiella pneumoniae common are causative organisms whereas in severely immune compromised patients, we would come across atypical pathogens [3]. The clinical symptoms of prostatic abscess include burning sensation while passing urine, urgency to pass urine, increased frequency of urination, sense of not completely emptying the bladder, and pain in the suprapubic or perineal region.. Some patients only have systemic symptoms, such as fever or malaise [2]. Risk factors of prostatic abscess in adults include diabetes mellitus, chronic kidney disease, liver liver abscess, cirrhosis, human immunodeficiency virus infection, and acquired immune deficiency syndrome. History of previous chemotherapy, previous transplant, or previous urological procedures present with an increased risk of developing prostatic abscess [4]. Very few cases of adolescent patients with prostatic abscess have been reported according to our review of literature. History of previous methicillin-resistant Staphylococcus aureus infection and chronic granulomatous disease were presumed to the predisposing factors in these reported patients of prostatic abscess in adolescent patients.<sup>4</sup> However, the most recent case had no identifiable risk factors [5]. The possible risk factors of the currently presented case were because of lack of preputial hygiene and perineal hygiene and a history of recurrent UTIs. There are no standard treatment protocols described for prostatic abscess. Review of literature describes drainage or transurethral deroofing of the abscess in all the previous adolescent patients. In case of slow response to antibiotics, surgical drainage is required as demonstrated by previously reported case reports [6]. Antibiotics alone as a treatment was found to be effective if patient is stable and size of prostatic abscess is less than 1 cm [7]. Oshinomi et al. [8] concluded that in patients with diffuse type prostatic abscess; use antibiotics whereas those with focal or multifocal-type prostatic abscess, consider surgical drainage by transurethral deroofing of the prostatic abscess. However, our case report demonstrated that these patients can be managed by antibiotics alone and they can be curative as well in an adolescent patient with prostatic abscess. In our reported case, antibiotics were effective as he was diagnosed and treated early and he did not have any underlying disease. We believe that treatment with adequate antibiotics for optimally selected adolescent patients with prostatic abscess can be an effective treatment modality.

#### Conclusion

Thus, we conclude that in a young adolescent patient with acute prostatic abscess, medical management with intravenous antibiotics deferring surgical drainage can be used an effective treatment option for management of this condition.

#### List of abbreviations:

MRI-magnetic resonance imaging

## **Conflicts of interest**

The authors declares that they do not have conflict of interest.

#### References

003

- Ackerman AL, Parameshwar PS, Anger JT.
   Diagnosis and treatment of patients with
   prostatic abscess in the post-antibiotic era.
   Int J Urol 2018; 25:103-10
   https://doi.org/10.1111/iju.13451.
- Ackerman AL, Parameshwar PS, Anger JT.
   Diagnosis and treatment of patients with prostatic abscess in the post-antibiotic era. Int J Urol 2018; 25:103-10 https://doi.org/10.1111/iju.13451.
- 3. Wein AJ, Kavoussi LR, Partin AW, et al. Campbell-Walsh Urology. 4. 11ed 2016. p. 304-29.
- Agochukwu NQ, Rastinehad AR, Richter LA, et al. Prostatic abscess in a pediatric patient with chronic granulomatous disease: report of a unique case and review of the literature. J Pediatr Surg 2012; 47:400-3; https://doi.org/10.1016/j.jpedsurg.2011.11.

### Funding

No funding was received for conducting this study.

- 5. Foster CE, Hulten KG, Janzen NK, et al. Pediatric prostatic abscess caused by methicillin-susceptible Staphylococcus aureus. Pediatr Infect Dis J 2017; 36:426-7. https://doi.org/10.1097.
- 6. Grabe M, Bartoletti R, Johansen TEB, et al. Guidelines on urological infections: European Association of Urology; 2015 Available at http://www.uroweb.org. Accessed June 10, 2019.
- 7. Chou YH, Tiu CM, Liu JY, et al. Prostatic abscess: Transrectal colour Doppler ultrasonic diagnosis and minimally invasive therapeutic management. Ultrasound Med Biol 2004; 30:719-24. https://doi.org/10.1016/j. ultrasmedbio.2004.03.014.
- 8. Oshinomi K, Matsui Y, Unoki T, et al. Treatment strategy for prostatic abscess: Eighteen cases' report and review of literature. Urol Sci 2018; 29:206-9. https://doi.org/10.4103/UROS.UROS\_59\_18